# Anatomical Variations of Nutrient Foramina in Dry Adult Human Clavicles: Morphological and Morphometrical Research

Priyanka Sharma<sup>1</sup>, Anupama Mahajan<sup>2</sup>, Poonam Verma<sup>3</sup>

Received on: 13 September 2022; Accepted on: 06 October 2022; Published on: 21 December 2022

# Abstract

Introduction: Clavicle is S shape modified long bone placed horizontally in the body. Nutrient artery is the principal source of the blood to a long bone, it enters the bone shaft through the nutrient foramen, predominantly during its growth period in the embryo, as well as during the early phases of ossification during childhood. Vascularized bone and joint allograft survival depend strongly on the blood supply of that bone. Aims and objectives: Estimated the number, location, direction, and distance of nutrient foramina from two ends, and were observed, photographed, and analyzed.

**Materials and methods:** In this study, 100 clavicle bones were observed, 50 on the right side and 50 on the left side of unknown age and sex. The clavicle bones were obtained from the department of anatomy in a tertiary care medical institute in Punjab.

**Results:** In this study, nutrient foramina were present in all clavicles (100%), out of which single foramina in 33 clavicles of right (66%) and 46 clavicles of left (92%), double foramina in 11 clavicles of the right (22%) and 3 clavicles of the left (6%), and three foramina in 1 clavicle of left (2%) and 6 clavicles of right (12%). Foramina directed toward the acromial end were 76.5% and toward the sternal end were 23.5%. Mostly nutrient foramina were present on middle one-third of the shaft (75%) and predominantly seen on the posterior surface (68.4%).

**Conclusion:** Nutrient foramen plays a crucial role in surgical, and orthopedical procedures such as bone grafting and bone transplantation, and is useful to safeguard arterial circulation during radiation treatment given during carcinoma in the neck.

Keywords: Clavicle, Nutrient artery, Nutrient foramina.

AMEI's Current Trends in Diagnosis & Treatment (2022): 10.5005/jp-journals-10055-0145

# INTRODUCTION

Human bodies are granted with the command of bipedal motion and the clavicle bone perform its function as a support to permit the free movement of the joints of the upper limb aside from the thoracic wall.<sup>1</sup> The clavicle bone is an adapted long bone which is kept transversally in the body and hypodermically at the origin of the neck. The clavicle conveys the weight of body from upper limb to the skeleton.<sup>2</sup> The name of clavicle bone comes from two words, that is, CLAVIS (a key) and ICLE (diminutive). It is also known as a collarbone and is denoted as a beauty bone due to its prominent shape in the body of females. It is more curved and broader in males than in females.<sup>3</sup>

A nutrient foramen is a customary hole in the bones, usually in the diaphysis, which provides a way for the blood vessels into the medullary cavity present in every bone and provides development and nourishment to it.<sup>4</sup> Blood supply to a long bone is provided by its nutrient artery, which enters the bone shaft from the nutrient foramen, predominantly while its development period in the fetus, as well as in the initial stages of bone formation during childhood.<sup>5</sup> The nutrient artery is a branch of the supraclavicular or clavicular branch of thoracoacromial artery.<sup>6,7</sup> However, the nutrient foramina present in the clavicle bones are clinically significant as these in order to overhaul the fractures in clavicle bones, which harvests observable complications such as injuries in brachial plexus and entrapment syndromes of supraclavicular nerves. Mostly, the clavicular bone fractures heal with good efficient results following inoperative treatment is no longer required.<sup>8</sup> The acquaintance of <sup>1–3</sup>Department of Anatomy, Sri Guru Ramdas University of Health Sciences, Amritsar, Punjab, India

**Corresponding Author:** Poonam Verma, Department of Anatomy, Sri Guru Ramdas University of Health Sciences, Amritsar, Punjab, India, Phone: +91 8283816579, e-mail: poonamabrol1@gmai.com

How to cite this article: Sharma P, Mahajan A, Verma P. Anatomical Variations of Nutrient Foramina in Dry Adult Human Clavicles: Morphological and Morphometrical Research. AMEI's Curr Trends Diagn Treat 2022;6(2):27–30.

Source of support: Nil Conflict of interest: None

nutrient foramen is significant in clinical measures like microsurgical vascularized bone transplantation and graft procedures of bones. As these methods are becoming widespread, knowledge concerned with the morphological depiction of these openings is useful to reserve the circulation of the affected bony parts. It is also helpful to the orthopedists for surgeries such as bone transplantation and bone grafting where blood supply is vital and should be conserved to promote fracture repair.<sup>9</sup> The Nutrient blood supply is extremely significant in the procedures like vascular bone grafting and must be conserved to encourage repair of fractures, a respectable quality of arterial supply is necessary for survival of osteocyte and osteoblast cell survival, as well as to help the healing of graft in the receiver.<sup>10,11</sup> Topographical knowledge is very useful to conserve arterial supply during radiation therapy.<sup>12</sup> Knowledge of these variations

<sup>©</sup> The Author(s). 2022 Open Access This article is distributed under the terms of the Creative Commons Attribution 4.0 International License (https://creativecommons. org/licenses/by-nc/4.0/), which permits unrestricted use, distribution, and non-commercial reproduction in any medium, provided you give appropriate credit to the original author(s) and the source, provide a link to the Creative Commons license, and indicate if changes were made. The Creative Commons Public Domain Dedication waiver (http://creativecommons.org/publicdomain/zero/1.0/) applies to the data made available in this article, unless otherwise stated.

in the nutrient foramina, help in placing internal fixation device in fractures of the clavicle.<sup>13</sup> Our study provides extra information and awareness of the topography of nutrient foramina, which will be useful in surgeries such as microsurgical repairs of displaced, malunited, or comminuted fractures of this beauty bone.<sup>14</sup>

# AIM AND OBJECTIVES

The objective of this research was to estimate the number, position, direction, and location of nutrient foramina in 100 dry adult human clavicle bones.

# MATERIALS AND METHODS

Research was carried out on 100 dry clavicle bones; 50 on the right side and 50 on the left side of a human whose age and sex were unknown, in the department of anatomy at a tertiary care medical institute of Punjab, India. In this study, number, location, direction, and distance from two ends were observed. Variations observed during the study were photographed and the data collected were analyzed and compared with the literature.

- Location: To observe the location, the shaft of the clavicle was divided into medial one-third, middle one-third, or lateral one-third distance of nutrient foramen was measured with the help of digital Vernier caliper (Fig. 1).
- Number of nutrient foramina: Observe the number of nutrient foramina in each clavicle bone with the help of a hand glass and noted it down (Figs 2 and 3).
- Position: It was observed in the relation to different surfaces of the clavicle, that is, anterior, posterior, superior, and inferior surfaces.
- Direction: The needle was used to note the foramina direction whether it was present toward the acromial end or toward the sternal end (Fig. 4).

# RESULTS

28

In this study, nutrient foramina were present in 100 clavicle bones, 50 clavicle bones (right) and 50 clavicle bones (left). Out of 100 bones, single foramina was present in 33 clavicle bones of the right (66%) and 46 clavicle bones of the left (92%) that were observed. Double foramina were present in 14 clavicles, out of which 11

clavicles of right (22%) and 3 clavicles of left (6%) were noticed (Fig. 2). Three foramina in the total 7 clavicles present, out of which, 6 clavicles of right (12%), 1 clavicle of left (2%) (Table 1; Fig. 3) were observed. Foramina directed toward the acromial end were 76.5%

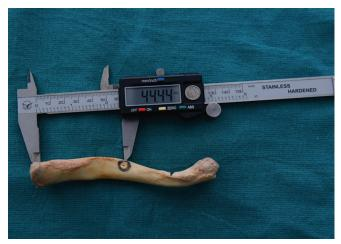

Fig. 1: Distance of nutrient foramen from sternal end

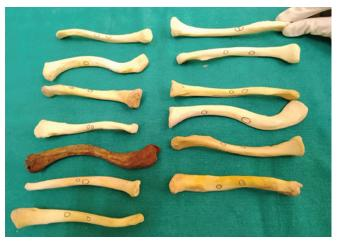

Fig. 2: Clavicle bones showing double foramina

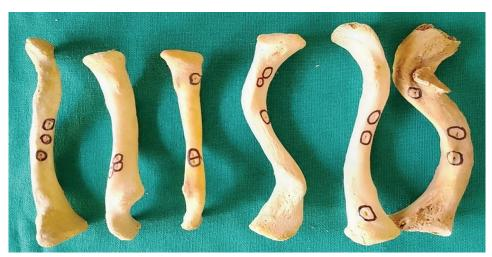

Fig. 3: Bone showing triple nutrient foramen

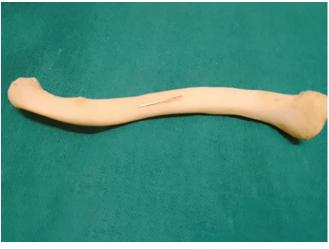

Fig. 4: Direction of nutrient foramen toward acromial end shown with inserted needle

| Table 1: Number of nutrient foramen in each clavicle bon | ies |
|--|-----|
|--|-----|

| Number of<br>nutrient foramen | Right clavicle<br>(n = 50) | Left clavicle<br>(n = 50) | <i>Total (n = 100)</i> |
|-------------------------------|----------------------------|---------------------------|------------------------|
| Single foramen                | 33 (66%)                   | 46 (92%)                  | 79 (79%)               |
| Double foramen                | 11 (22%)                   | 3 (6%)                    | 14 (14%)               |
| Triple foramen                | 6 (12%)                    | 1 (2%)                    | 7 (7%)                 |

#### Table 2: Direction of nutrient foramen

| Direction of nutrient<br>foramen | Number of nutrient<br>foramen | Frequency (%) |
|----------------------------------|-------------------------------|---------------|
| Toward acromial end              | 104                           | 76.4          |
| Toward sternal end               | 32                            | 23.6          |
| Total                            | 136                           | 100           |

#### Table 3: Location of nutrient foramen

| Location          | ocation Number of nutrient foramen |      |
|-------------------|------------------------------------|------|
| Middle one-third  | 102                                | 75   |
| Medial one-third  | 9                                  | 6.6  |
| Lateral one-third | 25                                 | 18.4 |
| Total             | 136                                | 100  |

#### Table 4: Position of nutrient foramen according to surfaces

| Surface showing presence of nutrient foramen | Number of nutrient<br>foramen | Frequency (%) |
|--|-------------------------------|---------------|
| Anterior                                     | 3                             | 2.3           |
| Posterior                                    | 93                            | 68.4          |
| Superior                                     | 4                             | 2.9           |
| Inferior                                     | 36                            | 26.4          |
| Total  | 136                           | 100           |

and toward the sternal end were 23.5% (Table 2; Fig. 4). Most of the nutrient foramina were present in the medial two-third of the shaft and on the posterior surface (Tables 3 and 4).

 Table 5: Comparison of different studies on the number of nutrient foramen

|                                       | Number of nutrient foramen in bones |       |       |
|---------------------------------------|-------------------------------------|-------|-------|
| Researchers                           | 1 (%)                               | 2 (%) | 3 (%) |
| Rai et al. <sup>17</sup>              | 42.5                                | 52.5  | 5     |
| Tanna and Tanna <sup>13</sup>         | 42                                  | 52.5  | 6     |
| Sahu and Meher <sup>18</sup>          | 43.38                               | 50.93 | 5.65  |
| Ratnesh et al. <sup>19</sup>          | 65                                  | 26.66 | 8.33  |
| Joshi and Mathur <sup>12</sup>        | 68                                  | 26    | 0     |
| Sinha et al. <sup>20</sup>            | 70                                  | 24    | 6     |
| Dakshayani and Shivanal <sup>21</sup> | 80                                  | 17    | 0     |
| This study                            | 79                                  | 14    | 7     |

# DISCUSSION

Blood supply of a bone is vital for the healing of fractured bone and wounds.<sup>15</sup> Nutrient arteries are the vital origin of blood supply to the bones.<sup>16</sup> Usually, clavicle bone has one nutrient foramen present on the shaft to allow the way to main nutrient artery.<sup>17</sup> With the help of nutrient foramen one or two main diaphyseal nutrient arteries enter the shaft obliquely, which travel into nutrient channels. Location of passage and angulation of these are almost invariable and normally pointed away from the dominant developing epiphysis.<sup>2</sup> Our research followed the universal rule that the direction of the growing end theory. The direction of nutrient foramina in bone with the development and bone formation was correlated by some authors.<sup>17</sup>

#### Number of Nutrient Foramina

In our study, most of the bones presented a single nutrient foramen as shown in Table 5, which are same as Ratnesh et al.<sup>19</sup> and Sinha et al.<sup>20</sup> but according to Rai et al.<sup>17</sup> Tanna and Tanna,<sup>13</sup> and Sahu and Meher<sup>18</sup> mostly found double nutrient foramina in clavicle bones.

## **Position of Nutrient Foramina**

According to Rai et al.,<sup>17</sup> Tanna and Tanna,<sup>13</sup> Sahu and Meher,<sup>18</sup> Sinha et al.,<sup>22</sup> and Dakshayani and Shivanal<sup>21</sup> observed that maximum foramina were present on the posterior surface similar to our study, but Ratnesh et al.<sup>19</sup> and Sinha et al.<sup>22</sup> in their studies showed that nutrient foramina was also located on the superior aspect of clavicle as well like our findings mentioned in Table 6.

#### Direction

In our study, nutrient foramina were present on the acromial end and sternal end, but according to Tanna and Tanna<sup>13</sup> and Sinha et al.<sup>20</sup> observed the direction of foramina only toward the acromial end.

### **Location of Nutrient Foramina**

According to the undermentioned studies (Table 7) nutrient foramina were mostly located in middle one-third of the clavicle bone; similarly, in the present study, 75% of nutrient foramina were located in the middle one-third of the clavicle and a minimum number of nutrient foramina were present on medial one-third.

| Researchers                           | Anterior surface (%) | Posterior (%) | Superior (%) | Inferior (%) |
|---------------------------------------|----------------------|---------------|--------------|--------------|
| Rai et al. <sup>17</sup>              | _                    | 64.6          | _            | 35.4         |
| Sinha et al. <sup>5</sup>             | _                    | 30            | _            | 69.7         |
| Tanna and Tanna <sup>13</sup>         | _                    | 63.45         | _            | 36.6         |
| Sahu and Meher <sup>18</sup>          | _                    | 63.1          | _            | 36.9         |
| Ratnesh et al. <sup>19</sup>          | _                    | 26.74         | 1.16         | 72.09        |
| Sinha et al. <sup>20</sup>            | _                    | 41.17         | 2.94         | 55.88        |
| Dakshayani and Shivanal <sup>21</sup> | _                    | 87.6          | _            | 12.4         |
| This study                            | 2.3                  | 68.4          | 2.9          | 26.4         |

#### T

#### Table 7: Location of nutrient foramen in various studies

| Researchers                   | Medial one-third (%) | Middle one-third (%) | Lateral one-third (%) |
|-------------------------------|----------------------|----------------------|-----------------------|
| Rai et al. <sup>17</sup>      | 15.4                 | 73.8                 | 10.8                  |
| Tanna and Tanna <sup>13</sup> | 18.3                 | 72                   | 9.8                   |
| Sahu and Meher <sup>18</sup>  | 19.04                | 71.42                | 9.52                  |
| Ratnesh et al. <sup>19</sup>  | 11.66                | 66.66                | 21.66                 |
| Sinha et al. <sup>20</sup>    | 10.29                | 70.58                | 19.11                 |
| This study                    | 6.6                  | 75                   | 18.4                  |

# CONCLUSION

The acquaintance of the number, location, and direction of nutrient foramina is extremely important in surgical measures, for example, repair of the coracoclavicular ligament, bone grafting, internal fixation technique, and transplant procedures. Nutrient foramen plays an essential role in a surgical and orthopedical trials such as bone grafting and bone transplantation, and is valuable to safeguard arterial supply during radiation therapy.

# ACKNOWLEDGMENT

The authors would like to express their heartfelt gratitude to all the faculty members of the Department of Anatomy for their assistance during their research work.

## REFERENCES

- 1. Kumar D, Raichandani L, Kataria SK, et al. Variation in number and position of nutrient foramen of clavicle: A morphological study in western Rajasthan. IP Indian J Anat Surg Head Neck Brain 2019;5(3): 67-71. DOI: 10.18231/j.ijashnb.2019.018.
- 2. Standring S. Gray's Anatomy: The Anatomical Basis of Clinical Practice, 40th edition. London, UK: Elsevier, 2008, pp.791–795.
- 3. Sen S, Maity K, Biswas S, et al. Morphometric study of clavicle of eastern Indian population. Ind J Basic Appl Med Res 2018;7(3): 295-307.
- 4. Malukar O, Joshi H. Diaphysial nutrient foramina in long bones and miniature long bones. NJIRM 2011;2(2):23-26.
- 5. Sinha P, Mishra SR, Kumar P, et al. Morphometric and topographic study of nutrient foramen in human clavicle in India. Int J Biol Med Res 2015;6(3):5118-5121.
- 6. Patel HG, Babariya D, Pensi CA. Nutrient foramina of dry human clavicle and their clinical significance. IJSR 2014;3(11):324-325.
- 7. Chaurasia BD, Chaurasia's Handbook of General Anatomy, 3rd and 4th editions. New Delhi, India: CBS Publishers & Distributors, 2009.
- 8. Khan LAK, Bradnock TJ, Scott C, et al. Fractures of the clavicle. J Bone Joint Surg Am 2009;91(2):447-460. DOI: 10.2106/JBJS.H.00034.

- 9. Longia GS, Ajmani ML, Saxena SK, et al. Study of diaphyseal nutrient foramina in human long bones. Acta Anat (Basel) 1980;107(4): 399-406. DOI: 10.1159/000145267.
- 10. Al Motabagoni. The arterial architecture of the human femoral diaphysis. J Anat Soc India 2002;51(1):27-31.
- 11. Craig JG, Widman D, van Holsbeeck M, et al. Longitudinal stress fracture: Patterns of edema and the importance of the nutrient foramen. Skeletal Radiol 2003;32(1):22-27. DOI: 10.1007/s00256-002-0597-6.
- 12. Joshi P, Mathur S. A comprehensive study of nutrient foramina in upper limb long bones of Indian population in Rajasthan state. Int J Med Res 2018;4(8):06-11.
- 13. Tanna NA, Tanna VA. Anatomical variation in position, direction and number of nutrient foramina in clavicles. Int J Med Sci Public Health 2015;4(3):357-359. DOI: 10.5455/ijmsph.2015.1412201468.
- 14. Ali FB, Ali M. Nutrient foramina in clavicles: An anatomical study on preserved dried bones. MedPulse Int J Anatomy 2020;13(3):48-50. DOI: 10.26611/10011331.
- 15. Johnson RW. A Physiological study of the blood supply of the diaphysis, J Bone Joint Surg 1927;9:153.
- 16. Moore KL, Dalley AF, Agur AMR. Clinically Oriented Anatomy, 5th edition. Lippincott Williams & Wilkins, 2006, p.729. Baltimore, US.
- 17. Rai R, Shrestha S, Kavitha B. Morphological and topographical anatomy of nutrient foramina in human clavicles and their clinical importance. J Dental Med Sci 2014;13(1):37-40.
- 18. Sahu SK, Meher D. Morphological and topographical anatomy of nutrient foramina in human clavicles of Eastern Odisha. Int J Appl Res 2017;3(4):521-530.
- 19. Ratnesh R, Kumar S, Fatima N, et al. Morphometric study of number, position and direction of nutrient foramen of clavicle in population of Bihar. J Med Clin Res 2018;6(1):32437-32441. DOI: 10.18535/jmscr// v6i1.07.
- 20. Sinha SK, Dhan MR, Hayat SMB, et al. Morphometric study in the variations of number, position and direction of nutrient foramen in the clavicle. Int J Anat Res 2020;8(2.1):7454-7457. DOI: 10.16965/ iiar.2020.137.
- 21. Dakshayani KR, Shivanal U. Morphological study of nutrient foramen in adult human clavicles. Int J Anat Res 2021;9(1.2):7886-7889. DOI: 10.16965/ijar.2020.255.